

The Most Common Ten Diseases in the Dental Department

Azhar Kharsa*

Orthodontist & Maxillofacial Orthopaedist, Kharsa Orthodontics, Saudi Arabia

*Corresponding author: Azhar Kharsa, Orthodontist & Maxillofacial Orthopaedist, Kharsa Orthodontics, Saudi Arabia; E-mail: dr.orth@gmail.com

Abstract

In this article the author focuses of the most common ten diseases and anomalies that come across our daily practice in the Dental Department of AHT-SA Hospital. The author depended on the statistics, cases reports and active cases of his daily practice. The most registered anomaly considered disease in the Orthodontic Department has been the Malocclusion. It's found out that 94% of the patient who visited the Orthodontic Clinic of A.H. Hospital have had a sort of Mal-Occlusion [1]. The other diseases that had been registered had been: the Dental Caries, Periodontitis, Cleft-Lip and Palate, Ectodermal Dysplasia, Dentigerous Cysts, Impacted Third Molars, Mouth breathing and Snoring, Diabetes and its dental aftermaths and Finally Achondroplasia.

Keywords: Orthodontist; Periodontitis; Achondroplasia

Introduction

This study has used the files, the notes and all the registrations and statistics of the hospital [2]. Despite that the diseases differ in their advent according to the region, the ethnic considerations and the patients' habits, however, the author tries in summarize the highest registered cases during the period of the latest 18 months within the Hospital.

The Most Numbered Diseases in the Orthodontic Clinic Have Been

Malocclusion

According to 1084 registered patients who visited the Orthodontic Clinic during the period of the study, it is found out that 1019 patients have shown a sort of Malocclusion, whose percentage is 94% of the whole patient's number. The Malocclusion is any abnormality in the maxillofacial structures, either of the Skeletal or Dental Aspects. The reasons of Malocclusion are complicated and mostly there is no specific reason for the Malocclusion (Profit et al.), as the hereditary interacts with the acquired reasons to effect the malocclusion (Figure 1). The treatments of malocclusion depend according to the age, evaluation and its

Received date: 03 February 2022; **Accepted date:** 09 February 2022; **Published date:** 15 February 2022

Citation: Azhar Kharsa (2022) The Most Common Ten Diseases in the Dental Department. SunText Rev Dental Sci 3(1): 154.

DOI: <https://doi.org/10.51737/2766-4996.2022.154>

Copyright: © 2022 Azhar Kharsa. This is an open-access article distributed under the terms of the Creative Commons Attribution License, which permits unrestricted use, distribution, and reproduction in any medium, provided the original author and source are credited.

grade [3]. The potential malocclusion of the growing child may be treated by the Orthodontic Growth Modification Appliances, like functional and extra-oral appliances. The Skeletal Malocclusion cases can be treated by the orthognathic approaches that include the three steps procedures of a- Presurgical Orthodontic Phase. b- Surgery. c- Postsurgical Orthodontic Phase. However, the most part of the Orthodontic Cases are within the range of Dental and Camouflaging approaches [4].



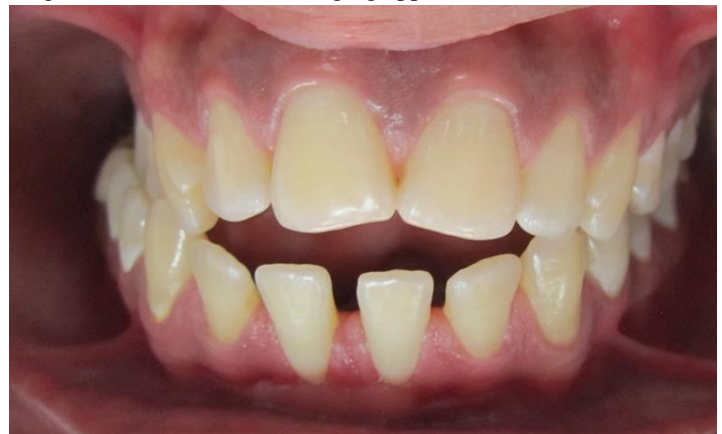

Figure 1: A Case of malocclusion, Class II D1 subdivision left side.

Dental Caries

The Dental Decay is the second common disease within the Orthodontic Clinic, as 976 of the patients who visited the Orthodontic Clinic about 90% showed dental caries at least once in their medical history. The reasons of Dental Caries include the bacterial and diet ones. The mean bacteria that contribute in the sequence of the dental caries may include the Lactic Bacilli and S.Mutans (Figure 2).



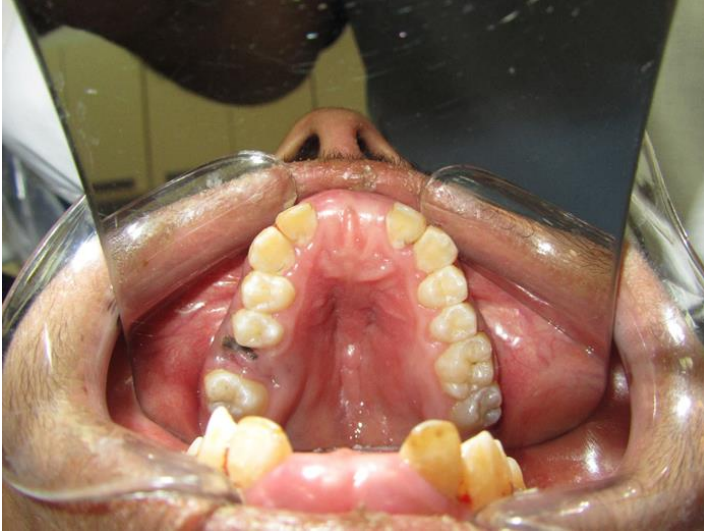

Figure 2: The dental Cary was the cause to destroy #16 as it looks as remaining roots.

In addition to the diet that must include that high dose of Glucose and “Starch”. The dental caries treatments include the restoration process after the proper “cleaning” of the decayed tissues.

The Periodontitis “Periodontal Lesions”

The Periodontal Lesions are common in the Orthodontic Clinics, as well. In the Statistics of A.H. Hospital of Tabuk it is found that 859 patients complained of a degree pertinent to the Periodontitis what forms 79.24% of the screened patients. The periodontal diseases simultaneously to dental caries etiology have bacterial and food accumulation reasons. The main bacteria that contribute to the Periodontitis are Streptococci and Staphylococci, however, the aforementioned bacteria need the appropriate environment for proliferation (Figure 3). The bacterial clusters start to be irremovable after 8-12 hours of their formation, what’s called the Plaque. The more time passes of the bacterial colonies’ formation, the more difficult their removal be. The next phase is the calculus formation when the Calcium Hydroxide, food debris and blood transudation. The Calculus increase the virulence of the periodontitis and becomes a hub of sequential bacterial accumulation. The treatment of the periodontitis starts by scaling, curettage and oral hygiene improvement for the long run

prognosis. Failure of periodontal lesions treatments may cause very negative sequelae on the affected teeth prognosis.



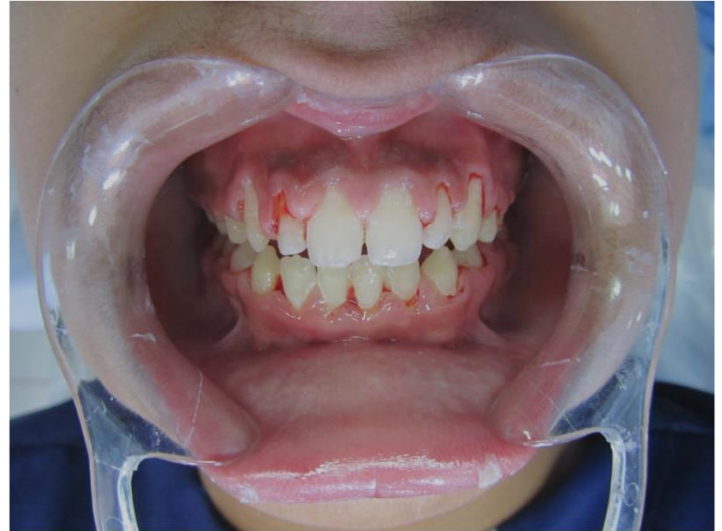

Figure 3: Gingival Hyperplasia as a result of Periodontitis.

Cleft-Lip and Palate

Cleft lip and cleft palate are openings or splits in the upper lip, the roof of the mouth palate or both (Figure 4). Its rate ranging from 1/1000 to 2.69/1000 amongst different parts of the world McLeod, Saeed, & Arana- Urioste, 2004.



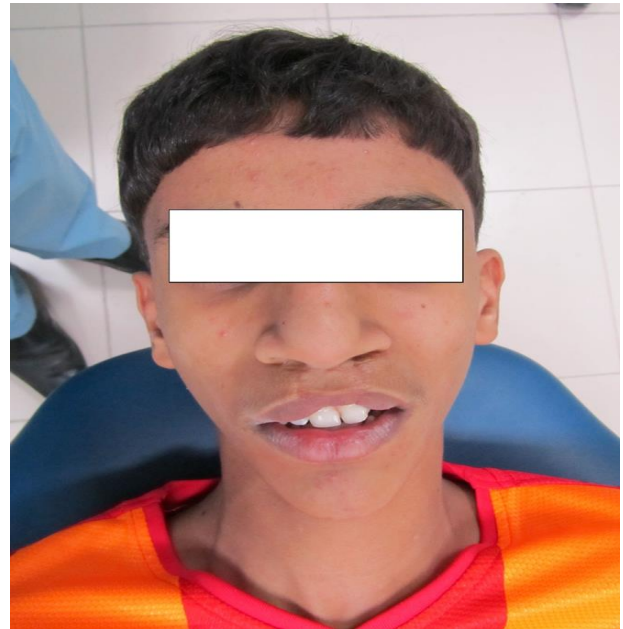

Figure 4: A Case of Cleft-Lip-Palate.

However the patient who visited the orthodontics clinic with any pertinent features of Cleft lip and Palate had been 18 for the study time duration, with percentage of 1.66% of the total patients’ numbers. Cleft lip and cleft palate result when facial structures that are developing in an unborn baby don’t close completely.

Cleft lip and cleft palate are among the most common birth defects. They most commonly occur as isolated birth defects but are also associated with many inherited genetic conditions or syndrome [5]. The treatments are surgical and orthodontic approaches according to the patient's age and chronicle phase (Figure 5).



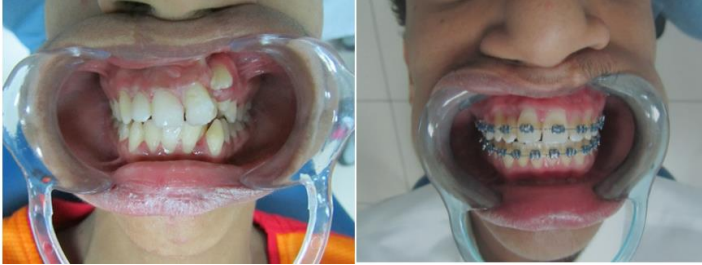

Figure 5: A Case of Bilateral Cleft Lip & Palate, before and after its Orthodontic Correction.

Ectodermal Dysplasia “Anhidrotic Ectodermal Dysplasia”

Anhidrotic ectodermal dysplasia abnormal tooth development resulting in missing teeth or growth of teeth that are peg-shaped or pointed. Tooth enamel is also defective. The patient who visited with this aforementioned disease has been 9 during the time of this study, what forms 0.83% of the total patients. Dental treatment is necessary and children as young as two years may need dentures.

Dentigerous Cysts

Dentigerous cyst, also known as follicular cyst is an epithelial-lined developmental cyst formed by accumulation of fluid between the reduced enamel epithelium and crown of an unerupted tooth. It is formed when there is an alteration in the reduced enamel epithelium and encloses the crown of an unerupted tooth at the cemento-enamel junction. The advent of this aforementioned disease has been 8 patients for the time of the study what forms 0.73 of the total patients' numbers. The treatment is surgical.

Impacted Third Molars

Impacted third molars Wisdom teeth are the third and last molars on each side of the upper and lower jaws. They are also the final teeth to erupt; they usually appear when a person is in their late teens or early twenties. Impacted wisdom teeth don't always cause symptoms. However, when an impacted wisdom tooth becomes infected, damages other teeth or causes other dental problems, you may experience some of these signs or symptoms:

- Red or swollen gums
- Tender or bleeding gums
- Jaw pain

- Swelling around the jaw
- Bad breath
- An unpleasant taste in your mouth
- Difficulty opening your mouth.

The registered cases as “Impacted Third Molars” have been 176 cases what is about 16.24% of the total numbers of the patients whom this study registered. The treatment is most probably surgical, in other word, surgical extraction(s) of the involved tooth “teeth”.

Mouth breathing “and snoring”

Chronic mouth breathing may adversely affect craniofacial development in children and may result in anatomical changes that directly impact the stability and collapsibility of the upper airway during sleep. Mouth breathing during sleep also presents additional problems that may make snoring worse. When you are breathing via your mouth instead of your nose, it causes the airway at the back of the throat to become drier. This can make your snoring even louder. The registered cases as “Mouth breathing and snoring” have been 98 cases what is about 9.04% of the total numbers of the patients whom this study registered. The treatment may be possible by a Removable Appliance Called De Luke Appliance.

Diabetes and its dental aftermaths

Unfortunately, many diabetic patients are unaware of the association between DM and oral health, and only a small percentage of them visit the dentist for routine dental check-ups. Changes in lifestyles control of blood glucose levels and self-care practices, regular dental check-ups with emphasis on periodontal assessment, and reinforcement of oral health instructions can effectively prevent oral aftermaths of the Diabetes. Orthodontic treatments are available under severe restrictions and according to the instructions of the endocrinologist, provided high standards of Oral Hygiene be insured during the whole treatment period. The registered cases as “diabetic cases” in orthodontic clinic have been 9 cases what is about 0.83% of the total numbers of the patients whom this study registered.

Achondroplasia

It is considered as a form of skeletal dysplasia dwarfism that manifests with stunted stature and disproportionate limb shortening [6]. Development of achondroplasia is due to the mutation of FGFR3 gene, which disrupts the maturation of chondrocytes found in the growth plate [7]. Orthodontics and dentofacial orthopaedics can cause speech and respiratory alterations and pathology. The registered cases as “achondroplasia” in orthodontic clinic have been 3 cases what is

about 0.27% of the total numbers of the patients whom this study registered (Figure 6).



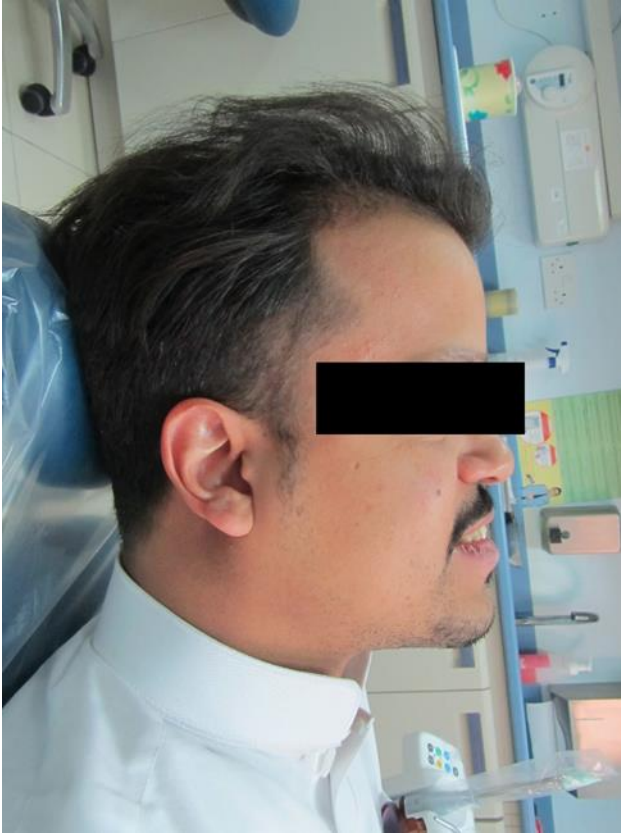

Figure 6: A Case of achondroplasia.

Conclusion

The statistics show that the Orthodontist has to be prepared to get along with all kinds of anomalies and diseases [8]. The more the orthodontists are well prepared to deal with the Dental, Maxillofacial and Systemic Diseases, the better results they have [9]. We should keep in mind that we are all doctors, health care practitioners that we must do our best in diagnosis, treatments and avoiding the side-effects.

References

1. Al Yami EA, Kuijpers-Jagtman AM, Van't Hof MA. Assessment of biological changes in a nonorthodontic sample using the PAR index. *Am J Orthod Dentofacial Orthop.* 1998; 114: 224-228.
2. Albino JE, Alley TR, Tedesco LA, Tobiasen JA, Kiyak HA, Lawrence SD. Esthetic issues in behavioural dentistry. *Annals Behavioural Med.* 1990; 12: 148-155.
3. Albino JEN, Lawrence SD, Tedesco LA. Psychological and social effects of orthodontic treatment. *J Behavioural Med.* 1994; 17: 81-98.
4. Alger DW. Appointment frequency versus treatment time. *Am J Orthod Dentofacial Orthop.* 1988; 94: 436-439.
5. Angermann R, Berg R. Evaluation of orthodontic treatment success in patients with pronounced Angle Class III. *J Orofac Orthop.* 1999; 60: 246-258.
6. Birkeland K, Boe OE, Wisth PJ. Relationship between occlusion and satisfaction with dental appearance in orthodontically treated and untreated groups. A longitudinal study. *Eur J Orthod.* 2000; 22: 509-518.
7. Cadman KC, Glover KE, Heo G, Warren S, Major PW. Orthodontic treatment outcome in a First Nations population in Alberta, Canada: a comparative study. *Am J Orthod Dentofacial Orthop.* 2002; 121: 396-402.
8. Fischer-brandies H, Orthuber W. A whole new development from the bending art system. *Orthod Fr.* 2003; 74: 499-510.
9. Geron S. Managing the orthodontic treatment of patients with advanced periodontal disease: the lingual appliance. *World J Orthod.* 2004; 5: 324-331.